Teaching NeuroImages: Amnesia due to fornix infarction

B.L. Adamovich, MD
G. Gualberto, MD
T. Roberts, MD
M.W. Haut, PhD
L. Gutmann, MD

Address correspondence and
reprint requests to Dr. Ludwig
Gutmann, Robert C. Byrd Health
Sciences Center, PO Box 9180,
WV University, Morgantown,
WV 26506-9180
lgutmann@wvu.edu

Figure Diffusion-weighted axial (A) and sagittal (B) MRI demonstrating an acute infarction of the anterior fornices



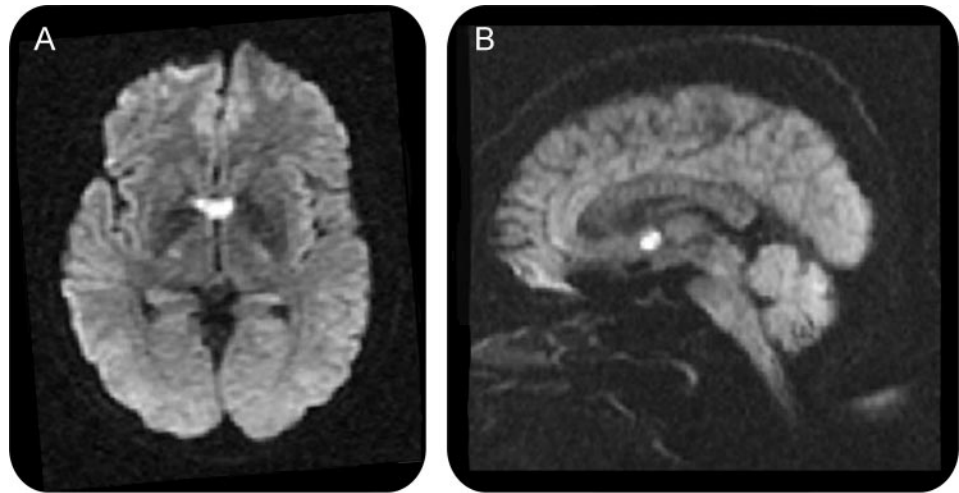

A 53-year-old right-handed teacher developed acute confusion and short-term memory difficulties, including significant retrograde and anterograde amnesia. Intellect remained intact. She repeated phrases spoken recently without recall and asked inappropriate questions.

Mini-Mental State Examination was normal except for inability to recall any of 3 objects after 5 minutes. She had no other neurologic abnormalities. CT angiogram and transesophageal echocardiogram showed no thromboembolic source. Amnesia persisted 2 months later.

Amnesia with infarction of anterior fornices (figure) has been rarely described. Small vessel disease of the perforating branches arising from the anterior cerebral or anterior communicating arteries^{1,2} was the likely source of the infarct.

REFERENCES

1. Moudgil SS, Azzouz M, Al-Azzaz A, Haut M, Gutmann L. Amnesia due to fornix infarction. *Stroke* 2000;31:1418–1419.
2. Gade A. Amnesia after operations on aneurysms of the anterior communicating artery. *Surg Neurol* 1982;18:46–49.

From the Robert C. Byrd Health Sciences Center, West Virginia University, Morgantown.

Disclosure: Dr. Adamovich and Dr. Gualberto report no disclosures. Dr. Roberts received funding for travel from Johnson & Johnson. Dr. Haut receives honoraria for serving on an NIH Study Section (Adult Psychopathology and Disorders of Aging Study Section); serves on the editorial board of *Aging, Neuropsychology and Cognition*; and has served as an expert witness in medicolegal proceedings. Dr. Gutmann has received research support for trials sponsored by Jacobus Pharmaceutical Company, Inc. (PI), Jacobus Pharmaceutical Company, Inc. (PI), Genzyme Corporation (PI), Schwarz Biosciences (coinvestigator), Avanair Pharmaceuticals (coinvestigator), and Biogen Idec, Inc. (coinvestigator).

Neurology[®]

Teaching *NeuroImages*: Amnesia due to fornix infarction

B. L. Adamovich, G. Gualberto, T. Roberts, et al.

Neurology 2009;73:e86

DOI 10.1212/WNL.0b013e3181bd80af

This information is current as of October 26, 2009

Updated Information & Services	including high resolution figures, can be found at: http://www.neurology.org/content/73/17/e86.full.html
References	This article cites 2 articles, 1 of which you can access for free at: http://www.neurology.org/content/73/17/e86.full.html##ref-list-1
Citations	This article has been cited by 1 HighWire-hosted articles: http://www.neurology.org/content/73/17/e86.full.html##otherarticles
Subspecialty Collections	This article, along with others on similar topics, appears in the following collection(s): All Cerebrovascular disease/Stroke http://www.neurology.org/cgi/collection/all_cerebrovascular_disease_stroke Infarction http://www.neurology.org/cgi/collection/infarction Memory http://www.neurology.org/cgi/collection/memory MRI http://www.neurology.org/cgi/collection/mri Stroke in young adults http://www.neurology.org/cgi/collection/stroke_in_young_adults
Permissions & Licensing	Information about reproducing this article in parts (figures, tables) or in its entirety can be found online at: http://www.neurology.org/misc/about.xhtml#permissions
Reprints	Information about ordering reprints can be found online: http://www.neurology.org/misc/addir.xhtml#reprintsus

Neurology® is the official journal of the American Academy of Neurology. Published continuously since 1951, it is now a weekly with 48 issues per year. Copyright . All rights reserved. Print ISSN: 0028-3878. Online ISSN: 1526-632X.

