Middle cerebral and anterior choroidal artery watershed infarction

Dimitri Renard · Eric Thouvenot · Diana Ratiu · Guillaume Taieb

Received: 14 December 2012 / Accepted: 4 February 2013 © Belgian Neurological Society 2013

Keywords Middle cerebral artery · Anterior choroidal artery · Watershed · Infarction · Stroke

A 73-year-old patient (with arterial hypertension, aortic biological prosthetic valve, and atrial fibrillation as cardiovascular risk factors) presented with acute left-sided hemiplegia, hemianesthesia, and homonymous hemianopsia. Brain magnetic resonance imaging (MRI) revealed restricted diffusion (Fig. 1) in two areas corresponding to the watershed territories between the middle cerebral (MCA) and the anterior choroidal artery (AChA) territory, i.e. in the anterior part of the temporal lobe (Fig. 1a) between the medial and the lateral area (vascularised by AChA and MCA, respectively) and between the pars medialis and the pars lateralis (Fig. 1b) of the pallidum (vascularised by AChA and MCA, respectively) [1, 2]. Magnetic resonance angiography (MRA) showed carotid T-occlusion (Fig. 1e). Intravenous thrombolysis was given, followed by endovascular mechanical thrombectomy resulting in complete recanalisation and clinical recovery. Four days later, MRI showed stable diffusion-weighted imaging (DWI) abnormalities, now also seen on fluid attenuated inversion recovery (FLAIR) sequence (Fig. 1c, d). Hypoperfusion in the proper MCA and/or AChA territories was probably less profound (explaining clinical recovery after treatment and absence of MRI abnormalities) than in their watershed area (leaving FLAIR abnormalities).

Published online: 16 February 2013

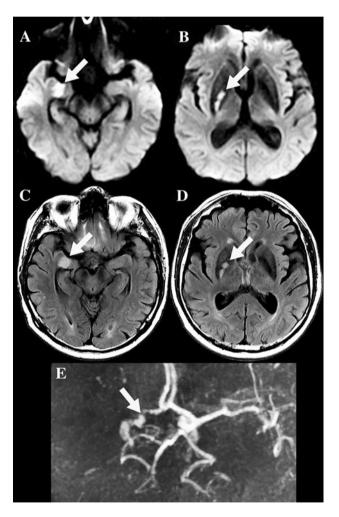

Fig. 1 DWI (**a** and **b**) and FLAIR (**c** and **d**) MRI showing hyperintensity in the anterior part of the temporal lobe between the medial and the lateral area (vascularised by AChA and MCA, respectively) and between the pars medialis and the pars lateralis of the pallidum (vascularised by AChA and MCA, respectively). MRA (**e**) showed carotid T-occlusion



D. Renard (⊠) · E. Thouvenot · D. Ratiu · G. Taieb Department of Neurology, CHU Nîmes, Hôpital Caremeau, Place du Pr Debré, 30029 Nîmes Cedex 4, France e-mail: dimitrirenard@hotmail.com

Conflict of interest We have no conflict of interest to declare.

 Hamoir XL, Grandin CB, Peeters A, Robert A, Cosnard G, Duprez T (2004) MRI of hyperacute stroke in the AChA territory. Eur Radiol 14:417–424

References

 Tatu L, Moulin T, Bogousslavsky J, Duvernoy H (1996) Arterial territories of human brain: brainstem and cerebellum. Neurology 47:1125–1135

