

# UCLA

## UCLA Previously Published Works

### Title

Progressive Focal Gray Matter Volume Loss in a Former High School Football Player: A Possible Magnetic Resonance Imaging Volumetric Signature for Chronic Traumatic Encephalopathy

### Permalink

<https://escholarship.org/uc/item/5wk8c8cd>

### Journal

American Journal of Geriatric Psychiatry, 24(10)

### ISSN

1064-7481

### Authors

Raji, Cyrus A  
Merrill, David A  
Barrio, Jorge R  
et al.

### Publication Date

2016-10-01

### DOI

10.1016/j.jagp.2016.07.018

Peer reviewed

# Progressive Focal Gray Matter Volume Loss in a Former High School Football Player: A Possible Magnetic Resonance Imaging Volumetric Signature for Chronic Traumatic Encephalopathy

Cyrus A. Raji, M.D., Ph.D.<sup>1</sup>,  
David A. Merrill, M.D., Ph.D.<sup>1</sup>,  
Jorge R. Barrio, Ph.D.,  
Bennet Omalu, M.D., M.P.H.,  
Gary W. Small, M.D.

*Here a case is presented of a 51-year-old former high school football player with multiple concussions, including one episode with loss of consciousness. The patient experienced 6 years of cognitive and mood decline, and his wife corroborated increasing memory loss, attentional difficulties, and depressed mood without suicidal ideation. He had been unable to maintain full-time employment because of progressive decline. Based on his presentation, he had been previously diagnosed with attention deficit hyperactivity disorder and bipolar disorder, type II. Neuropsychological tests indicated domain-specific cognitive impairment, and longitudinal volumetric magnetic resonance imaging (MRI) of the brain showed progressive brainstem, diencephalic, and frontal lobe atrophy. This regional volume loss correlated with the increased signal seen on tau and amyloid imaging (FDDNP-PET scan) of a*

*separate case of suspected chronic traumatic encephalopathy (CTE). Visual assessment of the MRI also showed evidence of old petechial hemorrhages in the frontal and temporal-parietal lobe white matter. This case raises the possibility of distinct quantitative and visual brain MRI findings in suspected CTE. (Am J Geriatr Psychiatry 2016; ■■■:■■-■■)*

**Key Words:** CTE, volumetric MRI, Neuroreader, FDDNP, brain PET

## INTRODUCTION

The relationship between American football and traumatic brain injury (TBI) has occupied an increasing focus in both the scientific literature and public discourse. Initial interest dates back almost a century to the description of the so-called punch drunk syndrome.<sup>1</sup> Even comparatively recent literature has pointed to specific memory deficits in football players after concussions sustained on the field.<sup>2</sup> However, it was only in the last decade where a pathologic basis for neuropathology related to contact sports—specifically football—was suggested with the description of chronic traumatic encephalopathy (CTE).<sup>3,4</sup> Additional postmortem cases suggest that a potentially high percentage of professional football players may have CTE.<sup>5</sup> Recent evidence also points to the presence of CTE in college football players, with at least one pathologically proven case in a 25-year-old former college football player.<sup>6</sup> Thus, although CTE has been predominantly described in former National Football League players, the presence of pathology in nonprofessional football players is largely unknown.

Concurrently, there has been developing interest in premortem diagnosis of CTE. Imaging has been a

Received May 6, 2016; revised July 6, 2016; accepted July 15, 2016. From the Departments of Radiology (CAR); Psychiatry and Biobehavioral Sciences (DAM, GWS); Molecular and Medical Pharmacology (JRB), David Geffen School of Medicine at University of California, Los Angeles, CLA, Los Angeles, CA; and Department of Pathology (BO), University of California Davis Medical Center, Davis, CA. Send correspondence and reprint requests to Dr. Cyrus A. Raji, David Geffen School of Medicine at UCLA, Department of Radiology, 10751 Wilshire Blvd. Unit 608, Los Angeles, CA 90024. e-mail: [cyrusraji@gmail.com](mailto:cyrusraji@gmail.com)

<sup>1</sup>These authors contributed equally to this work.

© 2016 American Association for Geriatric Psychiatry. Published by Elsevier Inc. All rights reserved.

<http://dx.doi.org/10.1016/j.jagp.2016.07.018>

particularly powerful application, with positron emission tomography (PET) scans using 2-(1-{6-[(2-[F-18] fluoroethyl) (methyl)amino]-2-naphthyl)ethylidene}malononitrile (FDDNP) revealing high signals in the brainstem, amygdala, and orbital frontal cortex.<sup>7,8</sup> These same brain region show high tau accumulation in autopsy cases of CTE. Diffusion tensor imaging has also suggested abnormalities in fractional anisotropy in patients with depression and anxiety after TBI.<sup>9</sup> Volumetric magnetic resonance imaging (MRI) has shown promise in identifying regionally specific volume loss in TBI,<sup>10</sup> but no known case examples are presented in the literature.

MR volumetrics quantify the size of brain structures. Currently, several U.S. Food and Drug Administration–cleared algorithms allow rapid, real-world quantification of clinical cases.<sup>11</sup> One newer U.S. Food and Drug Administration–cleared algorithm, Neuroreader (Brainreader ApS, Horsens, Denmark),<sup>12</sup> produces volumes of 45 different brain structures and shows agreement with manual hippocampal segmentation at both 1.5-T and 3.0-T field strengths. Here we describe the case of an individual with football-related cognitive and psychiatric symptoms. We applied Neuroreader to longitudinal scans done 4 years apart. The imaging and clinical findings are presented here followed by a contextual review of the literature.

## CASE PRESENTATION

### Informed Consent

After an initial discussion with the patient and his wife, the case report was drafted, and the patient and his wife personally reviewed the contents, offering feedback for improvement. Subsequently, the patient met with two co-authors (C.R. and D.M.) to ask questions about the manuscript submission process and to review the results of the patient's imaging, including the figures used for this report. Then, both the patient and his wife signed a consent form agreeing to the publication of this report with full understanding that they could retract such consent before publication. The UCLA Institutional Review Board was consulted regarding this report; however, the UCLA Institutional Review Board does not require approval of retrospective case studies involving less than three patients.

### History of Present Illness

The patient is a 51-year-old married man without developmental problems or prior psychiatric history who presented to our cognitive health clinic in 2016 with an approximately one decade history of problems with mood lability, attention, and short-term memory. He also reported increased impulse control issues over this same period. He described having to “jumpstart” his brain each morning by playing online chess and/or exercising to avoid episodes described as “cognitive voids” during which he cannot think clearly, and it was hard for him to remember things. His wife corroborated this history, adding that the patient experienced increasing difficulty maintaining his job performance in sales over this time period because of progressive deficits in concentration. They presented to our cognitive health clinic seeking clarity on the cause(s) of his symptoms, his diagnoses, and estimation of his prognosis.

### TBI History

The patient played football in high school for 3 years as a starting running back and defensive end. He was also a member of the special teams unit. Each of his three seasons consisted of approximately 10 games, plus full-contact practice 5 days a week from August through November (4 months per year). He went to a small high school; thus, he played “both ways,” starting on both offense and defense, plus participating in kickoffs and punt returns. Thus, he frequently played entire games without rest. During these games, he sustained multiple repetitive hits. As part of the patient's high school football training, he was taught to go “head to head” in his play, projecting his head forward to absorb impacts. It was seen as a positive to have “a lot of nicks on your helmet from the opposing players.” He estimated that, on average, he would sustain half a dozen noticeable blows to the head per game (for example, a hard head-to-head hit during a play or hitting the ground hard when tackled). Each practice included an average of three hard hits to the head. Thus, an estimate of the total number of head impacts for the patient across his high school career is about 900 (180 during games, plus 720 during practices).

At age 17, he had at least one major concussion leading to loss of consciousness of unknown duration. This happened during an opening kickoff return.

He was later told by his teammates that when he regained consciousness in the middle of the field, he got up and ran to the opponents' sideline bench by mistake. Despite this error, he was not taken out of the game and in fact played the entire game. He recalled experiencing dissociative sensations during the game, as if he were "watching himself play." That same week, the patient experienced headaches and difficulty sleeping but did not see a physician.

Before high school the patient played junior "Pee Wee" football at age 12 for 1 year but did not recall any concussive episodes during this time. The patient also boxed recreationally with friends from ages 11 to 13 years, but he also did not recall any concussions or loss of consciousness during this activity. After high school, the patient was on his college team, but although he participated in summer training camps, he did not start in any college games.

### Psychiatric and Medical History

The patient's first psychiatric contact was in 2004 when he sought treatment after the onset of the symptoms described in the history of present illness (see above). Based on his presentation, he was given diagnoses of attention deficit hyperactivity disorder and bipolar disorder, type II. He did not have any childhood history of attention deficit hyperactivity disorder, any history of major depressive episodes or hypomania, or any history of psychiatric hospitalizations. The patient has not had any suicidal ideation or suicide attempts. He has a medical history of coronary artery disease status postplacement of two bare metal stents.

### Social History

The patient had normal growth and development without learning disabilities. He did well in grade school and high school. The patient achieved 16 years of education and graduated from college with a degree in accounting. He has no history of military service. He had experienced a recent weight gain of 10 pounds and reported exercising several times per week with aerobics and strength training. According to the patient and his wife, he eats salmon two to three times a week, with flax and chia seeds. He is a nonsmoker and has no history of drug or alcohol abuse.

### Family History

There was a history of myocardial infarction and alcohol abuse in his father, who died when patient was 8 years old. The patient's mother experienced intense emotional stress after the death of her husband but had no formal psychiatric diagnosis.

### Medications

The patient takes dextroamphetamine/amphetamine salts for concentration, escitalopram and trileptal for mood, and memantine for cognition, as well as atorvastatin and clopidogrel for coronary artery disease. The patient also takes vitamin B complex and omega-3 fatty acid supplements.

### Laboratory Measurements

Routine blood work, including complete blood count, vitamin B<sub>12</sub>, and thyroid-stimulating hormone levels, did not show any abnormalities.

### Neuropsychology Tests

Computerized neuropsychological testing<sup>13</sup> revealed globally normal cognitive function with domain-specific abnormality of impaired executive function, including a Stroop test result<sup>14</sup> in the 16th percentile. Memory performance was in the normal range (55th percentile).

### Neuroimaging

The patient received two brain MRI scans, one in 2012 and one in 2016. Both scans were acquired with noncontrast T1-weighted three-dimensional magnetization-prepared rapid gradient-echo sequences on a 3-T MRI scanner. These images were then inputted into Neuroreader for volumetric analyses. Additional sequences included T2-weighted, fluid-attenuated inversion recovery, and gradient echo imaging.

Figure 1 shows Neuroreader results with abnormally low brainstem volumes, approximately two standard deviations lower than the software control group mean. Visual inspection of the images indicated areas of T1 hypointense and T2 hyperintense foci of encephalomalacia in the midbrain of the brainstem, consistent

**FIGURE 1.** MRI at year 4. Brainstem volume loss on Neuroreader quantitative volumetrics, with brainstem volume at approximately two standard deviations below the mean. Subtle, but multifocal, encephalomalacia of the midbrain is seen on T1-weighted images, with corresponding T2, and partial rim of fluid-attenuated inversion recovery (FLAIR) hyperintensity, seen.

Structures	Vol ml	Vol/mTIV ratio (%)	95% Conf Interval	Z-score
Left Pallidum	1.91	0.09	1.79 - 2.05	-0.14
Caudate	8.24	0.41	6.46 - 7.75	3.54
Right Caudate	3.97	0.20	3.22 - 3.86	2.76
Left Caudate	4.27	0.21	3.23 - 3.90	4.15
Brain Stem	20.63	1.01	20.71 - 22.61	-2.18
Frontal Lobe	418.10	20.54	412.64 - 440.53	-1.22
Right Frontal Lobe	207.16	10.18	205.54 - 219.47	-1.54
Left Frontal Lobe	210.94	10.36	206.96 - 221.21	-0.88

T1 Weighted
T2 Weighted
FLAIR

**FIGURE 2.** [A] Increased FDDNP signal in the midbrain on brain PET of an NFL player with suspected CTE. This correlates to the midbrain volume loss in the case we present [B], from the year 4 MRI brain scan of our patient. (Panel A adapted from Barrio et al., 2015.).



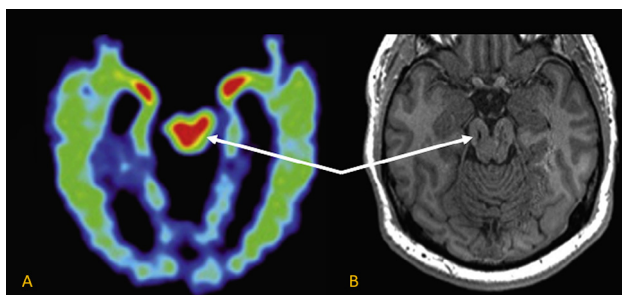

with atrophy. One of the foci on the right showed a faint crescentic focus of fluid-attenuated inversion recovery signal hyperintensity consistent with an old trauma. Figure 2 highlights the correlation between this regional atrophy and the known distribution of abnormally high signal on a separate case of suspected CTE, as imaged with the FDDNP-PET tracer. Figure 3

shows bifrontal volume loss with corresponding decreased mean volumes on Neuroreader output. Figure 4 shows blood products from old trauma in the right deep frontal white matter and basal ganglia (A) and areas of gliosis in the right superior frontal gyrus and left gyrus rectus (B and C). Figure 5 shows images of a cavum septum pellucidum and small foci of volume loss in the parietal-temporal white matter.

Table 1 shows the longitudinal structural changes over the 4 years between the two MRI scans. Total gray matter volume decreased by 14%, with the largest decreases seen in the midbrain, ventral diencephalon, and the frontal lobes. The patient did not have any volume loss in either the temporal or parietal lobes. No other areas of abnormally low volumes were calculated.

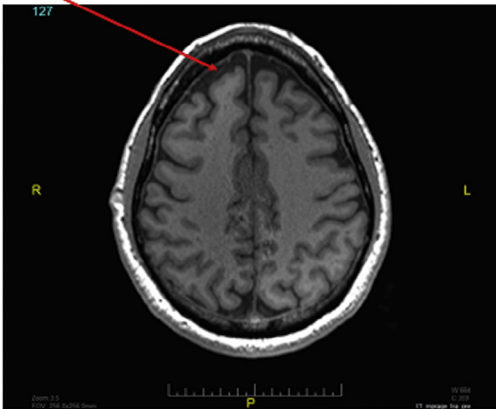
## DISCUSSION

This case documents what may be the first known example of longitudinal regional atrophy in a former high school football player with suspected CTE. Because a definitive diagnosis of CTE can only be made by autopsy, the patient's diagnosis remains uncer-

**FIGURE 3.** Axial T1-weighted MRI from year 4, showing bifrontal volume loss with matching decreased volumes on quantitative MRI. Overall, the frontal lobe volumes measure 1.22 standard deviations below the mean.

Structures	Vol ml	Vol/mTIV ratio (%)	95% Conf Interval	Z-score
Frontal Lobe	418.10	20.54	412.64 - 440.53	-1.22
Right Frontal Lobe	207.16	10.18	205.54 - 219.47	-1.54
Left Frontal Lobe	210.94	10.36	206.96 - 221.21	-0.88

**FIGURE 4.** [A] Petechial hemorrhage in the right extreme capsule (*arrow*), seen as a focal area of susceptibility on gradient echo imaging, from year 4 MRI. Bilateral hemosiderin staining in the posterior limbs of the internal capsule bilaterally are also suggestive of remote prior trauma. [B and C] Fluid-attenuated inversion recovery signal hyperintensities, most consistent with old petechial hemorrhage in the right superior frontal gyrus and left gyrus rectus, respectively.



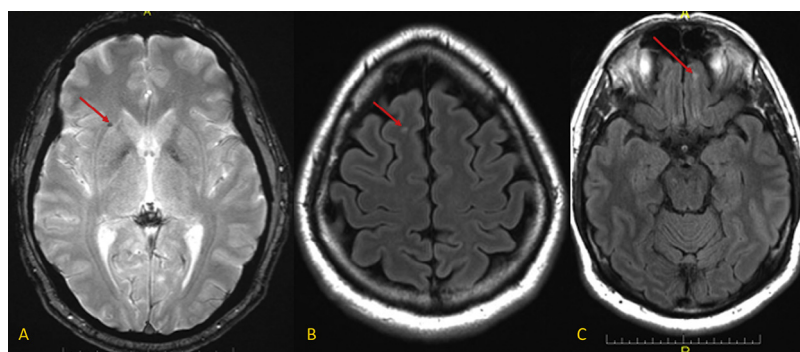

tain, but the history, progressive cognitive and mood decline, along with longitudinal brain atrophy make the possibility of CTE likely. Other supportive information is the correlation between the most severe regional volume loss and known areas of increased FDDNP-PET signal in a separate suspected case of CTE, which is consistent with multiple other reports, as well

as regions of tau accumulation in autopsy-confirmed cases of CTE.<sup>7,8</sup>

The longitudinal progression of atrophy is also in keeping with knowledge of CTE as a neurodegenerative process. The fact that hippocampal atrophy was not demonstrated in the patient scan is reassuring that the patient does not suffer from Al-

*Progressive Focal Gray Matter Volume Loss in a Former High School Football Player*

**FIGURE 5.** [A] Year 4 MRI shows a cavum septum pellucidum and vergae. [B and C] Areas of old white matter damage (*red circles*), most likely from old petechial hemorrhages.



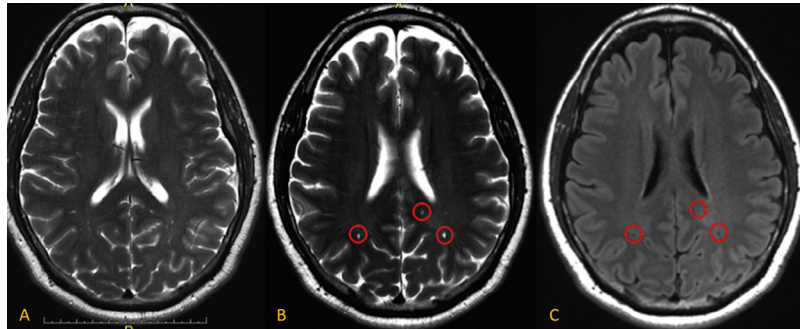

**TABLE 1. Longitudinal Brain Structural Changes**

Region	Volumes <sup>a</sup> (mL)		Percent Change
	Year 1	Year 4	
Total gray matter	616.8	530.7	-14
Brainstem	21.1	20.6	-2.7
Ventral diencephalon	12.6	11.3	-10.3
Frontal lobes	418.1	403.5	-3.6
Amygdala	3.23	3.24	+0.3
Hippocampus	9.02	9.49	+5.2

Note: <sup>a</sup>Average of right and left hemisphere volumes for frontal lobes, ventral diencephalon, amygdala, and hippocampus.

zheimer dementia.<sup>15</sup> The normal temporal lobes are also strongly suggestive that the patient does not suffer from frontotemporal dementia.<sup>16</sup> The combination of both psychiatric and executive function deficits is in keeping with the known symptoms of CTE<sup>17</sup> and matches the frontal lobe atrophy seen both qualitatively and quantitatively in this patient. It is also important to note the sensitivity of volumetric MRI for detecting atrophy with longitudinal scans.<sup>18</sup>

An additional MRI finding supporting possible CTE is a cavum septum pellucidum, a finding that, although itself nonspecific, has been seen in persons with CTE with a history of contact sports.<sup>19</sup> Although the patient was given a presumptive bipolar disorder diagnosis, volume loss associated with this disorder has been reported in the hippocampus and cerebellum,<sup>20</sup> both of which showed normal volumes in this patient. The normal hippocampal volume is consistent with the patient's preserved memory func-

tion and healthy lifestyle behaviors, such as fish consumption and physical exercise.<sup>21</sup> Additionally, the lack of amygdala atrophy is consistent with absence of suicidal ideation or attempts, as well as adequate treatment of psychiatric symptoms from any concussion-related brain damage. Indeed, prior research suggests that football-related head trauma may be potentially reversed with a comprehensive treatment approach.<sup>22</sup>

The findings of this one case report are preliminary. Additional studies, with comparisons with a control group, are required to see if these MRI findings apply at a group level. Additionally, correlation with amyloid and tau imaging is important, although such methods are not part of standard clinical practice. However, if replicated, these findings may constitute a specific MR volumetric signature of CTE. Volumetric MRI is also important for ruling out other conditions such as Alzheimer disease and frontotemporal dementia.

The idea of reform in football is not new. In 1904, 18 college football players died from field play and 159 were seriously injured, leading to new rules suggested by President Theodore Roosevelt himself for safer play and the eventual creation of the National Collegiate Athletic Association to protect players.<sup>23</sup> Ongoing attempts to enact new concussion protocols are vital in the protection of players at all levels, from high school to college to the professional level. Our work, taken together with prior literature, suggests that additional protection for football players at all levels is critical. Because contact sports such as

football continue to be played, serious consideration will need to be rendered regarding applying quantitative imaging, neuropsychology testing, and functional medical assessments at baseline and follow-up for contact sport participants to successfully identify and treat those suffering from TBI and suspected CTE.

*Special acknowledgment is reserved for M. Reza Raji, M.D., M.P.H., for his separate external editorial feedback. Drs. Barrio, Omalu, and Small have financial interests in TauMark, LLC, which has licensed the [F-18]FDDNP patents from UCLA. Dr. Raji consults for the Change Your Brain Change Your Life and Brainreader ApS. Dr. Merrill has no disclosures.*

## References

1. Martland HS: Punch drunk. *JAMA* 1928; 91:1103–1107
2. Yarnell PR, Lynch S: Progressive retrograde amnesia in concussed football players: observation shortly postimpact. *Neurology* 1970; 20:416–417
3. Omalu BI, DeKosky ST, Minster RL, et al: Chronic traumatic encephalopathy in a National Football League player. *Neurosurgery* 2005; 57:128–134, discussion 128–134
4. Omalu BI, DeKosky ST, Hamilton RL, et al: Chronic traumatic encephalopathy in a national football league player: part II. *Neurosurgery* 2006; 59:1086–1092, discussion 1092–1083
5. Bieniek KF, Ross OA, Cormier KA, et al: Chronic traumatic encephalopathy pathology in a neurodegenerative disorders brain bank. *Acta Neuropathol* 2015; 130:877–889
6. Mez J, Solomon TM, Daneshvar DH, et al: Pathologically confirmed chronic traumatic encephalopathy in a 25-year-old former college football player. *JAMA Neurol* 2016; 73:353–355
7. Small GW, Kepe V, Siddarth P, et al: PET scanning of brain tau in retired national football league players: preliminary findings. *Am J Geriatr Psychiatry* 2013; 21:138–144
8. Barrio JR, Small GW, Wong KP, et al: In vivo characterization of chronic traumatic encephalopathy using [F-18]FDDNP PET brain imaging. *Proc Natl Acad Sci USA* 2015; 112:E2039–E2047
9. Alhilali LM, Delic JA, Gumus S, et al: Evaluation of white matter injury patterns underlying neuropsychiatric symptoms after mild traumatic brain injury. *Radiology* 2015; 277:793–800
10. Ross DE, Ochs AL, Seabaugh J, et al: NeuroQuant(R) revealed hippocampal atrophy in a patient with traumatic brain injury. *J Neuropsychiatry Clin Neurosci* 2012; 24:E33
11. Brewer JB: Fully-automated volumetric MRI with normative ranges: translation to clinical practice. *Behav Neurol* 2009; 21:21–28
12. Ahdidan J, Raji CA, DeYoe EA, et al: Quantitative neuroimaging software for clinical assessment of hippocampal volumes on MR imaging. *J Alzheimers Dis* 2015; 49:723–732
13. Iverson GL, Brooks BL, Ashton Rennison VL: Minimal gender differences on the CNS vital signs computerized neurocognitive battery. *Appl Neuropsychol Adult* 2014; 21:36–42
14. Stroop JR: Studies of interference in serial verbal reactions. *J Exp Psychol* 1935; 18:643–662
15. Brueggen K, Dyrba M, Barkhof F, et al: Basal forebrain and hippocampus as predictors of conversion to Alzheimer's disease in patients with mild cognitive impairment—a multicenter DTI and volumetry study. *J Alzheimers Dis* 2015; 48:197–204
16. Boccardi M, Laakso MP, Bresciani L, et al: The MRI pattern of frontal and temporal brain atrophy in fronto-temporal dementia. *Neurobiol Aging* 2003; 24:95–103
17. Maas A: Traumatic brain injury: changing concepts and approaches. *Chin J Traumatol* 2016; 19:3–6
18. Ross DE: Review of longitudinal studies of MRI brain volumetry in patients with traumatic brain injury. *Brain Inj* 2011; 25:1271–1278
19. Costanza A, Weber K, Gandy S, et al: Contact sport-related chronic traumatic encephalopathy in the elderly: clinical expression and structural substrates. *Neuropathol Appl Neurobiol* 2011; 37:570–584
20. Redlich R, Almeida JJ, Grotegerd D, et al: Brain morphometric biomarkers distinguishing unipolar and bipolar depression. A voxel-based morphometry-pattern classification approach. *JAMA Psychiatry* 2014; 71:1222–1230
21. Raji CA, Erickson KI, Lopez OL, et al: Regular fish consumption and age-related brain gray matter loss. *Am J Prev Med* 2014; 47:444–451
22. Amen DG, Wu JC, Taylor D, et al: Reversing brain damage in former NFL players: implications for traumatic brain injury and substance abuse rehabilitation. *J Psychoactive Drugs* 2011; 43:1–5
23. Klein C: How Teddy Roosevelt Saved Football. 2012. <http://www.history.com/news/how-teddy-roosevelt-saved-football>. Accessed on April 24, 2016