# Gadolinium-Based Contrast Agent Extravasation Mimicking Subarachnoid Hemorrhage After Electroconvulsive Therapy

Onur Taydas<sup>1</sup>, Hayri Ogul<sup>2</sup>, Halil Ozcan<sup>3</sup>, Mecit Kantarci<sup>2</sup>

## Key words

- Contrast extravasation
- Electroconvulsive therapy
- Magnetic resonance imaging
- Subarachnoid hemorrhage

#### Abbreviations and Acronyms

CT: Computed tomography ECT: Electroconvulsive therapy FLAIR: Fluid-attenuated inversion recovery MRI: Magnetic resonance imaging SAH: Subarachnoid hemorrhage

From the <sup>1</sup>Department of Radiology, Erzincan University Mengücek Gazi Training and Research Hospital, Erzincan; and Departments of <sup>2</sup>Radiology and <sup>3</sup>Psychiatry, Medical Faculty, Ataturk University, Erzurum, Turkey

To whom correspondence should be addressed: Hayri Ogul, M.D. [E-mail: drhogul@gmail.com]

#### Citation: World Neurosurg. (2018) 114:130-133. https://doi.org/10.1016/j.wneu.2018.03.063

Journal homepage: www.WORLDNEUROSURGERY.org

Available online: www.sciencedirect.com

1878-8750/\$ - see front matter  $\odot$  2018 Elsevier Inc. All rights reserved.

# **INTRODUCTION**

Electroconvulsive therapy (ECT) is a safe method that has been applied for many years in medical treatment–resistant depression treatment. Intracranial bleeding is seen rarely in this procedure.<sup>1</sup> Subarachnoid hemorrhage (SAH) occurs in the subarachnoid space of the brain, usually of arterial origin and rarely of venous origin.<sup>2</sup> Here we report the case of a patient with extravasation of gadolinium-based contrast into the subarachnoid space mimicking SAH after ECT.

# **CASE PRESENTATION**

ECT was planned in a 70-year-old male patient who was followed up in our hospital due to medical treatment—resistant depression. Pre-ECT intravenous contrast-enhanced magnetic resonance BACKGROUND: Electroconvulsive therapy (ECT) is a safe method that has been applied for many years in medical treatment – resistant depression treatment. In this case report, contrast extravasation due to deterioration of the blood-brain barrier after ECT mimicking subarachnoid hemorrhage (SAH) on magnetic resonance imaging (MRI) is discussed.

CASE DESCRIPTION: A 70-year-old male patient who underwent ECT presented with sulcal hyperintensities suggesting subarachnoid hemorrhage on fluid-attenuated inversion recovery sequence of MRI obtained after ECT. However, there was no evidence to suggest SAH on nonenhanced brain computed tomography.

CONCLUSION: It should be kept in mind that patients may have contrast extravasation due to deterioration of the blood-brain barrier after ECT, and other alternative methods should be used for the diagnosis of SAH in these patients, not MRI.

imaging (MRI) was obtained to exclude organic disorders in the patient before 4 hours from ECT, and this MRI was evaluated as normal (Figure 1). One day after ECT was administered, the patient developed a headache. However, no features were found in the neurologic examination and laboratory findings of the patient. Noncontrast MRI was then performed to exclude a possible acute pathology in the patient after 23 hours ECT. On MRI, from sulcal hyperintensities were seen in the fluidattenuated inversion recovery (FLAIR) sequence, suggesting SAH (Figure 2). However, because of the lack of clinical evidence suggesting SAH in the patient, nonenhanced brain computed tomography (CT) was applied to support the diagnosis after 3 hours from second MRI. There was no evidence to suggest SAH on CT (Figure 3). To exclude SAH exactly, lumbar puncture was also performed. It was proved that there was no SAH on lumbar puncture. Hence the hyperintensities in FLAIR were thought to be due to the extravasation of gadolinium-based contrast into the subarachnoid space as a consequence of deterioration of the blood-brain barrier after ECT.

### **DISCUSSION**

In this case report, contrast extravasation due to ECT-induced deterioration of the blood-brain barrier after ECT mimicking SAH on MRI is discussed. Contrast extravasation in the brain has been previously reported on both CT3 and MRI.4,5 However, these studies were more focused on the contrast extravasation seen in intracerebral hemorrhage. A case report by Kothari et al<sup>6</sup> presented a patient with extravasation of gadoliniumbased contrast agent into the subdural space mimicking spinal subdural hematoma after lumbar puncture. To the best of our knowledge, there is no case report in English literature that presents MRI of gadolinium-based contrast extravasation into the subarachnoid space mimicking SAH after ECT.

The incidence of subarachnoid hemorrhage is 10-16/100,000, but this rate increases with age. Subarachnoid

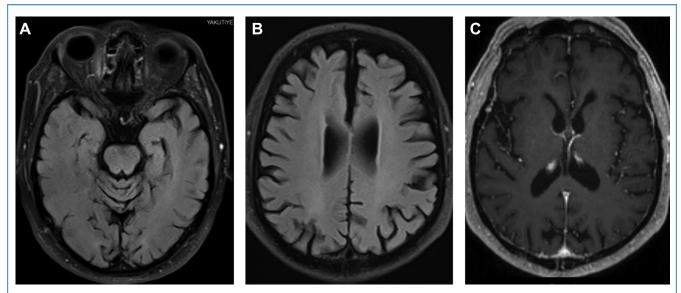

Figure 1. Fluid-attenuated inversion recovery (A and B) and postcontrast (C) magnetic resonance imaging obtained before electroconvulsive therapy

not showing any significant features.

hemorrhages may occur due to trauma, aneurysm, vascular malformations, bleeding disorders, or brain tumors, but 20% of cases have no known cause.<sup>7</sup>

Noncontrast head CT is quite successful in the diagnosis of SAH, although in

clinically suspected cases, lumbar puncture should be performed. In recent years, it has been reported that MRI (especially FLAIR, proton density, diffusion-weighted imaging, and gradient echo sequences) is successful in the diagnosis of SAH.8

The FLAIR magnetic resonance sequence is conventional imaging technique commonly used for brain imaging. This pulse sequence is used effectively in demonstration of lesions within the cerebrospinal fluid. Failed suppression of

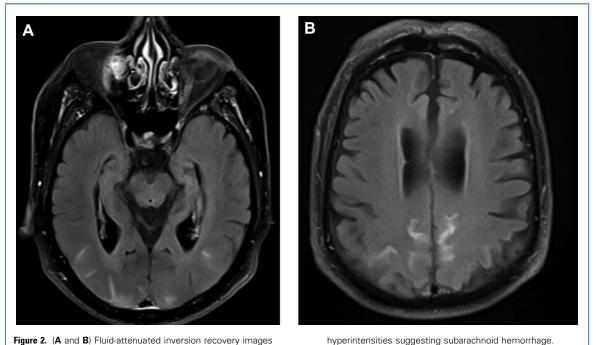

hyperintensities suggesting subarachnoid hemorrhage.

obtained after electroconvulsive therapy showing sulcal

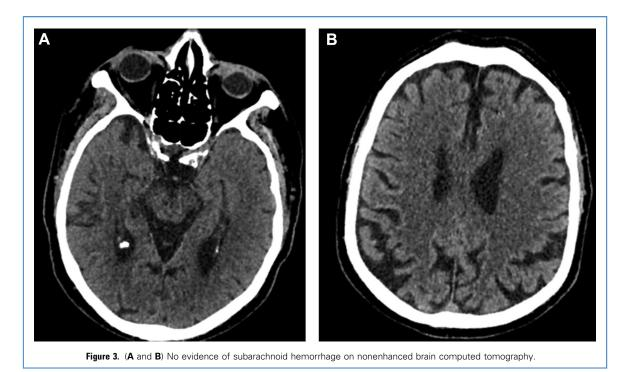

sulcal fluid on cerebral FLAIR imaging is called "hyperintense cerebrospinal fluid."<sup>9</sup> The FLAIR magnetic resonance sequence is a commonly used imaging method for the description of diseases affecting the cerebrospinal fluid such as subarachnoid hemorrhage, leptomeningitis, leptomeningeal metastasis, meningeal carcinomatosis, venous thrombosis, and postocclusive reactive hyperemia.<sup>9-11</sup>

On normal healthy individuals, CT or MRI evidence of the presence of the gadolinium within the cerebrospinal fluid has not been reported previously in the literature. However, it has been reported that there is gadolinium diffusion into ventricles in patients with chronic renal disease.4-12 Some cerebral diseases such as stroke, previous surgery, high-grade glioma, and meningioma can result in blood-brain barrier breakdown. Bozzao et al<sup>13</sup> reported that there is FLAIR magnetic resonance evidence of gadolinium leakage into the subarachnoid space 2-24 hours after intravenous injection of the contrast media. The investigators found that the patient group has sulcal increased intensity in FLAIR sequence, while the controls have no pathologic signal into the subarachnoid space.

Sulcal hyperintensity on FLAIR MRI is associated with frequently acute subarachnoid hemorrhage.<sup>9</sup> Our patient had no clinical findings of the subarachnoid hemorrhage. Because ECT causes breach in the blood-brain barrier, we thought that gadolinium leak into the subarachnoid space is responsible from sulcal high signals.

ECT is a safe treatment method. In a study involving 20,000 patients who underwent ECT procedure, mortality was present in 4 of them. One of these patients died of intracerebral hemorrhage.<sup>14</sup> There are only 2 cases in the literature with intracerebral hematoma after ECT.<sup>1,15</sup>

ECT leads to an increase in blood-brain barrier permeability. This is thought to be due to sudden fluctuations in blood pressure, an increase in cerebral blood flow, and increased vascular permeability during the procedure. Transient brain edema following ECT is also linked to this increase in permeability.<sup>16</sup>

In conclusion, it should be kept in mind that patients may have contrast extravasation due to deterioration of the bloodbrain barrier after ECT, and alternative methods should be used for the diagnosis of SAH in these patients, not MRI.

# REFERENCES

- I. Carlson EW, Weeks H, Couldwell WT, Kalani MYS. Intraparenchymal hemorrhage after electroconvulsive therapy. Interdisc Neurosurg. 2017; 9:89-91.
- Sano H, Satoh A, Murayama Y, Satoh A, Murayama Y, WFNS Cerebrovascular Diseases and Treatment Committee. Modified World Federation of Neurosurgical Societies subarachnoid hemorrhage grading system. World Neurosurg. 2014;83:801-807.
- Yoon W, Seo JJ, Kim JK, Cho KH, Park JG, Kang HK. Contrast enhancement and contrast extravasation on computed tomography after intra-arterial thrombolysis in patients with acute ischemic stroke. Stroke. 2004;35:876-881.
- 4. Murai Y, Ikeda Y, Teramoto A, Tsuji Y. Magnetic resonance imaging-documented extravasation as an indicator of acute hypertensive intracerebral hemorrhage. J Neurosurg. 1998;88:650-655.
- Schindlbeck KA, Santaella A, Galinovic I, Krause T, Rocco A, Nolte CH, et al. Spot sign in acute intracerebral hemorrhage in dynamic TIweighted magnetic resonance imaging. Stroke. 2016;47:417-423.
- Kothari PD, Hanser EM, Wang H, Farid N. Active extravasation of gadolinium-based contrast agent into the subdural space following lumbar puncture. Clin Imaging. 2016;40:591-593.
- 7. Linn F, Rinkel G, Algra A, Van Gijn J. Incidence of subarachnoid hemorrhage: role of region, year, and rate of computed tomography: a meta-analysis. Stroke. 1996;27:625-629.

\_ \_.....

- Connolly ES Jr, Rabinstein AA, Carhuapoma JR, Derdeyn CP, Dion J, Higashida RT, et al. Guidelines for the management of aneurysmal subarachnoid hemorrhage: a guideline for healthcare professionals from the American Heart Association/American Stroke Association. Stroke. 2012;43: 1711-1737.
- 9. Tha KK, Terae S, Kudo K, Miyasaka K. Differential diagnosis of hyperintense cerebrospinal fluid on fluid-attenuated inversion recovery images of the brain. Part II: non-pathological conditions. Br J Radiol. 2009;82:610-614.
- 10. Maeda M, Yagishita A, Yamamoto T, Sakuma H, Takeda K. Abnormal hyperintensity within the subarachnoid space evaluated by fluid-attenuated inversion-recovery MR imaging: a spectrum of central nervous system diseases. Eur Radiol. 2003; 13(suppl 4):L192-L201.
- Taoka T, Yuh WT, White ML, Quets JP, Maley JE, Ueda T. Sulcal hyperintensity on fluid-attenuated

inversion recovery MR images in patients without apparent cerebrospinal fluid abnormality. AJR Am J Roentgenol. 2001;176:519-524.

- Lev MH, Schaefer PW. Subarachnoid gadolinium enhancement mimicking subarachnoid hemorrhage on FLAIR MR images. Fluid-attenuated inversion recovery. AJR Am J Roentgenol. 1999;173: 1414-1415.
- Bozzao A, Floris R, Fasoli F, Fantozzi LM, Colonnese C, Simonetti G. Cerebrospinal fluid changes after intravenous injection of gadolinium chelate: assessment by FLAIR MR imaging. Eur Radiol. 2003;13:592-597.
- 14. Matthew JR, Constan E. Complications following ECT over a three-year period in a state institution. Am J Psychiatry. 1964;120:1119-1120.
- Weisberg LA, Elliott D, Mielke D. Intracerebral hemorrhage following electroconvulsive therapy. Neurology. 1991;41:1849.

 Andrade C, Bolwig TG. Electroconvulsive therapy, hypertensive surge, blood-brain barrier breach, and amnesia: exploring the evidence for a connection. J Ect. 2014;30:160-164.

**CASE REPORT** 

Conflict of interest statement: The authors declare that the article content was composed in the absence of any commercial or financial relationships that could be construed as a potential conflict of interest.

Received 4 February 2018; accepted 9 March 2018

Citation: World Neurosurg. (2018) 114:130-133. https://doi.org/10.1016/j.wneu.2018.03.063

Journal homepage: www.WORLDNEUROSURGERY.org

Available online: www.sciencedirect.com

1878-8750/\$ - see front matter  $\odot$  2018 Elsevier Inc. All rights reserved.