Unilateral Absence of the Basal Ganglia on ¹²³I-Ioflupane DaTScan

Yaser Baghdadi, MD, MSc,* Se Jin Anh, MD,† Allan Brook, MD,† Renee Moadel, MD,* and Leonard M. Freeman, MD*

Abstract: This 33-year-old man presented with hemorrhagic stroke manifesting with left hemiparesis and right ptosis. Angiography revealed no patent carotids. The anterior and middle cerebral arteries were filling collaterally through the posterior vertebrobasilar pathway. The presumptive diagnosis was moyamoya disease. The etiology of the bleeding was right basilar tip aneurysm that subsequently had partial coil placement. Months later, the neck of the aneurysm perforated and second coiling was performed. Later on follow-up, patient developed left hand tremor. A radionuclide DATscan revealed total absence of right-sided basal ganglia activity. A possible etiology was occlusion of the middle cerebral artery's lenticulostriate branches.

Key Words: basal ganglia, ¹²³I-ioflupane, DATscan, moyamoya, stroke, ischemia (*Clin Nucl Med* 2019;44: 842–843)

Received for publication May 22, 2019; revision accepted May 23, 2019.

From the *Divisions of Nuclear Medicine, and †Neuroradiology, Department of Radiology, Montefiore Medical Center & the Albert Einstein College of Medicine, Bronx, NY.

Conflicts of interest and sources of funding: none declared.

Correspondence to: Leonard M. Freeman, MD, Divisions of Nuclear Medicine, Montefiore Medical Center, 111 E 210 St, Bronx, New York 10467. E-mail: lfreeman@montefiore.org.

Copyright © 2019 Wolters Kluwer Health, Inc. All rights reserved.

ISSN: 0363-9762/19/4410-0842 DOI: 10.1097/RLU.0000000000002743

REFERENCES

- Liu W, Xu G, Liu X. Neuroimaging diagnosis and the collateral circulation in moyamoya disease. *Interv Neurol*. 2013;1:77–86.
- Tarasow E, Kulakowska A, Lukasiewicz A, et al. Moyamoya disease: diagnostic imaging. Pol J Radiol. 2011;76:73–79.
- 3. Xie A, Luo L, Ding Y, et al. Ischemic and hemorrhagic moyamoya disease in adults: CT findings. *Int J Clin Exp Med.* 2015;8:21351–21357.
- Subramaniam RM, Frey KA, Hunt CH, et al. ACR-ACNM practice parameter for the performance of dopamine transporter (DAT) single photon emission computed tomography (SPECT) imaging for movement disorders. *Clin Nucl Med.* 2017;42:847–852.
- Dellavedova L, Giorgetti A, Maffioli LS. Impact of ¹²³I-ioflupane SPECT in patient management: essential tremor. Clin Nucl Med. 2016;41:e154–e155.
- Seifert KD, Wiener JI. The impact of DaTscan on the diagnosis and management of movement disorders: A retrospective study. Am J Neurodegener Dis. 2013:2:29–34.
- Gayed I, Joseph U, Fanous M, et al. The impact of DAT scans in the diagnosis of Parkinson disease. Clin Nucl Med. 2015;40:390–393.
- Colosimo C. Abnormal DAT scan in a case of unilateral hand tremor associated with caudate infarct. *Parkinsonism Relat Disord*. 2010;16:356–357.
- Lei Z, Kan X, Yandong Z, et al. Treatment strategies for aneurysms associated with moyamoya disease. *Int J Med Sci.* 2015;12:234–242.
- Bear MF, Connors BW, Paradisco MA. Neuroscience: Exploring The Brain.
 2nd ed. Philadelphia, PA: Lippincott Williams & Wilkins Publishers; 2001: 163–252.

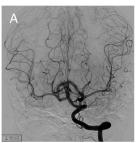

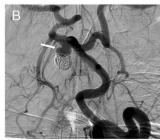

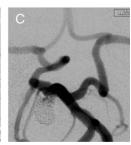

FIGURE 1. Posteroanterior view of a digital subtraction angiogram of the left vertebral artery (A) demonstrates large posterior cerebral arteries feeding the bilateral anterior circulation due to bilateral carotid artery occlusions. The etiology of the carotid occlusions was felt to likely be due to moyamoya disease. ^{1–3} Transporter function available from the ¹³¹I-ioflupane (DAT) scan has provided an invaluable diagnostic tool to assist in distinguishing Parkinson disease from other possible etiologies associated with tremors. 4-7 One other previously reported DAT scan showed unilateral absence of caudate uptake in a patient with a hand tremor.8 The current case shows total unilateral absence of both caudate and putamen functions. Magnified caudally angulated view of the left vertebral artery (B, arrow) shows a recurrence of the previously coiled basilar tip aneurysm at the neck with a maximal dimension of 5×3 millimeters. Such aneurysms are often associated with moyamoya disease. The aneurysm was successfully treated with 2 detachable coils (C).

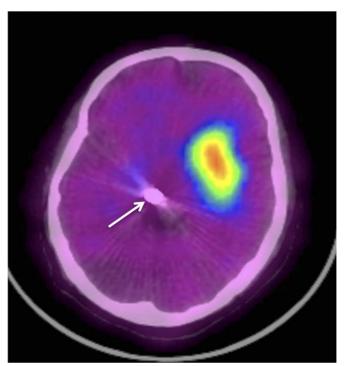

FIGURE 2. Transaxial SPECT image from a ¹³¹I-ioflupane (DAT) scan shows total absence of caudate or putamen activity on the right. This is often due to an occlusion of the lenticulostriate branches of the right middle (and possibly, anterior) cerebral arteries. These vessels constitute the major blood supply of the basal ganglia. ¹⁰ The metallic coil is seen to the right of midline (arrow). The DAT scan has evolved into a major diagnostic tool for the diagnosis of movement disorders.