

Novel Use of Dual-Lumen Catheter for Irrigation and Drainage After Evacuation of Chronic Subdural Hematoma

Diem Kieu Tran¹, Peter Tretiakov¹, Julia Brock², Jefferson Chen¹, Sumeet Vadera¹

Key words

- Chronic
- Drain
- Evacuation
- Hematoma
- Subdural

Abbreviations and Acronyms

cSDH: Chronic subdural hematoma CT: Computed tomography POD: Postoperative day

From the ¹Department of Neurological Surgery, University of California, Irvine; and ²Department of Neurological Surgery, University of California, Los Angeles, California, USA

To whom correspondence should be addressed: Diem Kieu Tran, M.D.

[E-mail: diemkt@uci.edu]

Citation: World Neurosurg. (2019) 132:343-346. https://doi.org/10.1016/j.wneu.2019.08.225

Journal homepage: www.journals.elsevier.com/world-neurosurgery

Available online: www.sciencedirect.com

1878-8750/\$ - see front matter © 2019 Elsevier Inc. All rights reserved.

INTRODUCTION

Chronic subdural hematoma (cSDH) is a common pathology that affects 1-5 per 100,000 individuals annually. After cSDH development, natural physiologic sequelae lead to a gradual enlargement of the cSDH, primarily through formation of a subdural neomembrane.2 Patients may present with a multitude of different symptoms including headache, seizures, focal deficit, gait difficulty, and memory deficits. Traditionally, cSDH can be treated with surgical evacuation when symptomatic or close observation when minimal symptoms present, but optimal treatments remain a topic of debate. The standard treatment for cSDH is burn hole evacuation, which can be performed in the operating room or at the bedside.³ The use of a subgaleal or subdural drain after burr hole evacuation has been shown to be safe and reduce recurrence rates of cSDH, with no difference in recurrence rates between the 2 types of drains.4-9 In a separate study, the recommended

■ BACKGROUND: Chronic subdural hematoma (cSDH) is an intracranial pathology most commonly affecting elderly patients. Patients may present with worsening headache, seizures, weakness, balance and gait problems, and memory deficits. Even in patients undergoing hematoma evacuation, there is a substantial risk for recurrence. The authors present the first use of an irrigating external ventricular drain in the United States in the perioperative management of a patient with cSDH treated with craniotomy (IRRAS, Stockholm, Sweden).

■ CASE DESCRIPTION: An 82-year-old male presented with right-sided weakness, confusion, and right-sided neglect with expressive aphasia. He was found to have a large 2.5-cm cSDH with a 9-mm left-to-right midline shift. The patient was treated with a minicraniotomy to evacuate the hematoma and placement of an irrigating drain in the subdural space. The patient was discharged home on postoperative day 3 without complication. He was at neurologic baseline 2 weeks later on follow-up.

■ CONCLUSIONS: The use of an irrigating drain for perioperative management of cSDH is a novel means to prevent recurrence and warrants further exploration.

treatment was burr hole drainage with irrigation of the fluid, followed by drainage with a closed-system drainage. The use of subgaleal drains with external ventricular catheters has proven beneficial in preventing reaccumulation of subdural

fluid. Ou et al¹² recommend exhaustive drainage of a subgaleal drain with injection of urokinase as a method to minimize rates of recurrence.

The authors present the first use of the IRRAflow irrigating drainage system

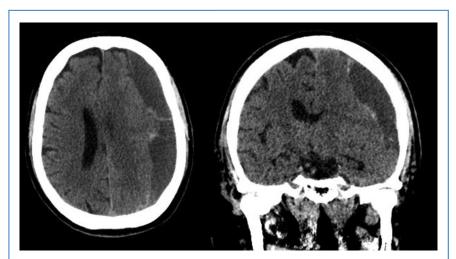

Figure 1. Preoperative axial and corona head computed tomography shows 25-mm thick mixed attenuating left extraoxial hematoma causing 9 mm rightward midline shift and subfalcine herniation.

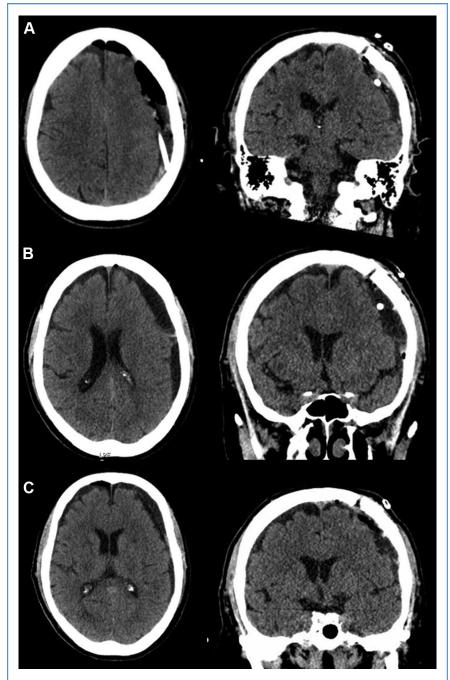

Figure 2. (**A**–**C**) Axial and coronal head computed tomography (CT). (**A**) Postoperative day 1 scan shows pneumocephalus measuring up to 20-mm thick along the left frontal convexity and 11-mm thick residual extraaxial fluid/hemorrhage along with persistent 9-mm rightward midline shift and subfalcine herniation. (**B**) Postoperative day 2 scan shows stable 11-mm thick residual extraaxial fluid/hemorrhage and decrease in rightward midline shift now measuring 5 mm with improvement of subfalcine herniation. (**C**) Postoperative day 3 axial and coronal head CT shows 5-mm thick residual extraaxial fluid collection with no midline shift.

(IRRAS, Stockholm, Sweden) for perioperative management of a chronic subdural in a patient who underwent craniotomy and hematoma evacuation.

CASE PRESENTATION

An 82-year-old male presented with confusion, right-sided weakness and neglect, and expressive aphasia. Physical

examination revealed dysarthria, mild word-finding difficulties, and 4/5 strength throughout his right side with a right-sided pronator drift. The patient stated that he fell 2 months before presentation and was not taking any anticoagulants. Laboratory values were all within normal limits. Computed tomography (CT) of the brain showed a 2.5-cm left convexity mixeddensity extraaxial hematoma causing 9-mm rightward midline shift and subfalcine herniation (Figure 1). The patient was treated with minicraniotomy for evacuation of the subdural hematoma due to the large cSDH size and because the patient was symptomatic. During surgical evacuation of the hematoma, it was noted that the brain did not reexpand significantly and therefore, the IRRAflow irrigating drain system was placed in the subdural space. The drain was set to drain at a pressure of 5 cm H2O and irrigating at a rate of 10 mL/hour of normal saline. Computed tomography (CT) scan on postoperative day (POD) 1 showed extensive pneumocephalus and residual 11-mm subdural fluid collection along with a persistent o-mm midline shift (Figure 2A). At this point, the decision was made to lower the drainage pressure to -5cm H₂O and increase the irrigating rate to 90 mL/hour. CT scan on POD 2 showed improvement in subdural fluid collection now measuring 7 mm with a 2-mm midline shift (see Figure 2B). The drain was removed that afternoon, and the patient was discharged on POD 3. Head CT done before discharge showed continued improvement in subdural fluid collection and complete resolution of the midline shift (Figure 2C). The patient was seen on POD 14 with complete resolution of symptoms (Figure 3).

Operative Technique

The patient was positioned supine with the head turned toward the opposite side of the subdural hematoma. The epicenter of the subdural was located and marked. An incision was marked and a minicraniotomy ≈5 cm in size was created. Copious irrigation was performed until no further clot was identified. The inner membrane was opened, and edges were coagulated. At this point, it was noted that the brain was not reexpanding, so the IRRAflow (Figure 4) drain was inserted into the subdural space and connected to

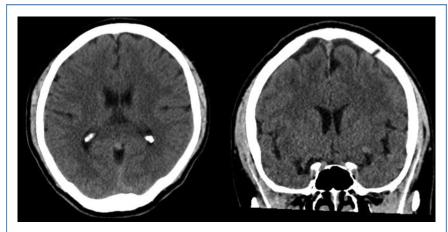

Figure 3. Postoperative day 14 axial and coronal head computed tomography shows complete resolution of subdural hematoma.

the pump system. The dura was loosely closed, and the bone flap was replaced. The drain was set to drain at 5 cm $\rm H_2O$ and an irrigation rate of 10 mL/hour of fluid.

DISCUSSION

Chronic subdural hematoma is a common neurosurgical condition; however, treatment paradigms are still a topic of much debate. There is no uniformity about which strategies are best, such as the role of burr hole, twist drill, or craniotomy, in cSDH among neurosurgeons. There is also no uniformity over use of irrigation or drains. ^{13,14} Although irrigation and drainage protocols have been developed and described, this is the first use of an IRRAflow irrigation and drainage system for cSDH described in the United States.

There has been considerable evidence supporting the use of external drains after the evacuation of subdural hematomas. ¹⁵⁻¹⁹ The drains significantly reduce the recurrence rate of subdural hematoma. ⁵ There are many benefits of a closed irrigation and drainage system when

FRYS

O PROS

Figure 4. Schematic diagram of the IRRAflow drain and pump inside the brain.

compared with other protocols that have been described. The main benefit is that because the device incorporates an irrgation port connected to a pump, there is no need for routine flushing of the drain, which can be a nidus for infection. There is also a theoretical benefit to continuous irrigation and drainage of the subdural space with small amounts of irrigation when compared with sporadic injections performed at varying time points. In this case, we found that increasing the rate of irrigation and drainage caused a radiologic decrease in the size of the residual SDH postoperatively. Having the ability to adjust the amount of irrigation provides additional control of the system and allows for custom treatments based on imaging studies and clinical symptoms.

This catheter is a new, intelligent, and automated fluid exchange system that allows for the active management of intracranial pressure and cerebrospinal fluid. IRRAflow is the first dual-lumen catheter design to be employed in fluid management and allows for the previously passive, gravity-driven process of drainage to become active. This new design allows for the immediate drainage of excess fluid, a step of paramount importance as it results in a lower risk of a subsequent stroke. Previously, external ventricular drains had to be monitored for possible occlusions and replaced or flushed manually, when necessary. The IRRAflow automates this process, allowing for more continuous treatment. The system follows an irrigation and aspiration cycle continuously, thereby ridding the system of possible occlusions before they can form fully. Replacement of the catheter is then no longer necessary, and this creates a closed system of treatment, which can reduce risk of infection.

There is obvious evidence that irrigation works in treatment of chronic subdural. With the use of this external ventricular drain, there is continuous irrigation and drainage, which can help reduce the residual subdural fluid from surgery.

CONCLUSION

Chronic subdural hematomas are one of the most common neurosurgical pathologies but can be difficult to completely treat given the high recurrence rates. The use of a dual-lumen catheter with irrigation and drainage capabilities can effectively treat and prevent reaccumulation of the subdural fluid.

ACKNOWLEDGMENT

We would like to acknowledge Tess Marhofer for Figure 4.

REFERENCES

- I. Fogelholm R, Waltimo O. Epidemiology of chronic subdural hematoma/rigi. Acta Neurochirurg. 1975;32:247-250.
- Schachenmayr W, Friede RL. The origin of subdural neomembranes. I. Fine structure of the dura-arachnoid interface in man. Am J Pathol. 1978;92:53-68.
- 3. Svien HJ, Gelety JE. On the surgical management of encapsulated subdural hematoma. a comparison of the results of membranectomy and simple evacuation. J Neurosurg. 1964;21:172-177.
- Lega BC, Danish SF, Malhotra NR, Sonnad SS, Stein SC. Choosing the best operation for chronic subdural hematoma: a decision analysis. J Neurosurg. 2010;113:615-621.
- Weigel R, Schmiedek P, Krauss JK. Outcome of contemporary surgery for chronic subdural haematoma: evidence based review. J Neurol Neurosurg Psychiatry. 2003;74:937-943.
- Williams GR, Baskaya MK, Menendez J, Polin R, Willis B, Nanda A. Burr-hole versus twist-drill drainage for the evacuation of chronic subdural haematoma: a comparison of clinical results. J Clin Neurosci. 2001;8:551-554.
- Sousa EB, Brandão L, Tavares CB, Borges IB, Neto NG, Kessler IM. Epidemiological

- characteristics of 778 patients who underwent surgical drainage of chronic subdural hematomas in Brasilia, Brazil. BMC Surg. 2013;13:5.
- Soleman J, Lutz K, Schaedelin S, et al. Subperiosteal vs subdural drain after burr-hole drainage of chronic subdural hematoma: a randomized clinical trial (cSDH-Drain-Trial) [e-pub ahead of print]. Neurosurgery. https://doi.org/10. 1093/neuros/nyzo95, accessed July 27, 2019.
- Sjavik K, Bartek J Jr, Sagberg LM, et al. Assessment of drainage techniques for evacuation of chronic subdural hematoma: a consecutive population-based comparative cohort study.
 | Neurosurg. 2017:1-7.
- 10. Lee J, Ebel H, Ernestus R, Klug N. Various surgical treatments of chronic subdural hematoma and outcome in 172 patients: is membranectomy necessary? Surg Neurol. 2004;61:523-527.
- Ishfaq A. Outcome in chronic subdural hematoma after subdural vs. subgaleal drain. J Coll Physicians Surg Pak. 2017;27:419-422.
- Ou Y, Dong J, Wu L, et al. An exhaustive drainage strategy in burr-hole craniostomy for chronic subdural hematoma. World Neurosurg. 2019;126: e1412-e1420.
- Cenic A, Bhandari M, Reddy K. Management of chronic subdural hematoma: a national survey and literature review. Can J Neurol Sci. 2005;32:501-506.
- 14. Santarius T, Lawton R, Kirkpatrick PJ, Hutchinson PJ. The management of primary chronic subdural haematoma: a questionnaire survey of practice in the United Kingdom and the Republic of Ireland. Br J Neurosurg. 2008;22: 529-534.
- Carlsen JG, Cortnum S, Sorensen JC. Recurrence of chronic subdural haematomata with and without post-operative drainage. Br J Neurosurg. 2011;25:388-300.
- 16. Kiymaz N, Yilmaz N, Mumcu C. Controversies in chronic subdural hematoma; continuous drainage

- versus one-time drainage. Med Sci Monit. 2007;13: CR240-CR243.
- Komotar RJ, Starke RM, Connolly ES. The role of drain placement following chronic subdural hematoma evacuation. Neurosurgery. 2010;66:N15-16.
- 18. Santarius T, Kirkpatrick PJ, Ganesan D, et al. Use of drains versus no drains after burr-hole evacuation of chronic subdural haematoma: a randomised controlled trial. Lancet (London, England). 2009;374:1067-1073.
- 19. Santarius T, Qureshi HU, Sivakumaran R, Kirkpatrick PJ, Kirollos RW, Hutchinson PJ. The role of external drains and peritoneal conduits in the treatment of recurrent chronic subdural hematoma. World Neurosurg. 2010;73:747-750.
- 20. Gazzeri R, Galarza M, Neroni M, Canova A, Refice GM, Esposito S. Continuous subgaleal suction drainage for the treatment of chronic subdural haematoma. Acta Neurochir (Wien). 2007; 149:487-493 [discussion: 493].
- Ishibashi A, Yokokura Y, Adachi H. A comparative study of treatments for chronic subdural hematoma: burr hole drainage versus burr hole drainage with irrigation. Kurume Med J. 2011;58: 35-39.

Conflict of interest statement: The senior author (Sumeet Vadera) is a consultant for the company IRRAS. The remaining authors have no disclosures or conflicts of interest.

Received 25 July 2019; accepted 29 August 2019 Citation: World Neurosurg. (2019) 132:343-346. https://doi.org/10.1016/j.wneu.2019.08.225

Journal homepage: www.journals.elsevier.com/world-neurosurgery

Available online: www.sciencedirect.com

1878-8750/\$ - see front matter © 2019 Elsevier Inc. All rights reserved.