Medicine, Miami, provided expertise in determining the metabolic studies in case 1.

References

1. Venkata C, Fishcer A, McClean W: Cerebellar hemorrhage complicating isovaleric acidemia. *Neurology* 1981;31:746-748.

2. Volpe J: Neurology of Newborn Vol. XXII in Major Problems in Clinical Pediatrics. Philadelphia, WB Saunders Co, 1981, pp 383-403.

3. Inoue S, Krieger I, Sarnaik A: Inhibition of bone marrow stem cell growth in vitro by methylmalonic acid. *Pediatr Res* 1981;15:95-98.

4. Shuman RM, Leach RW, Scott CR: The neuropathology of non-ketotic and ketotic hyperglycinemias: Three cases. *Neurology* 1978;28:139-146.

 Baumgartner K, Ando T, Nyhan WL: Nonketotic hyperglycinemia. J Pediatr 1969;75:1022.
Slager UT, Berggrem RC: Non-ketotic

hyperglycinemia: Report of a case and review of clinical, chemical and pathological changes. Ann

Neurol 1977;1:399.

7. Ziter FA, Bray PF, Madsen JA: The clinical findings in a patient with non-ketotic hyperglycinemia. *Pediatr Res* 1968;2:250.

8. Anderson JM: Spongy degeneration in the white matter of the CNS in the newborn: Pathological findings in those infants, one with hyperglycinemia. J Neurol Neurosurg Psychiatry 1969; 32:328.

9. Friede RL: Developmental Neuropathology: Dysplasias of Cerebellar Cortex. New York, Springer Publishing Co Inc, 1975, pp 336-338.

10. Pape KE, Armstrong DL, Fitzhardinge PM: CNS pathology associated with mask ventilation in the very low birth weight infant: A new etiology for intracerebellar hemorrhage. *Pediatrics* 1976;58:473.

11. Pearson HA, Shulman NR, Marder VJ, et al: Isoimmune neonatal thrombocytopenia purpura. *Blood* 1964;23:154.

12. Simmons MA, Adcock EW, Bard H, et al: Hypernatremia and intracranial hemorrhage in neonates. N Engl J Med 1974;291:6-11.

13. Corbet AJ, Adams JM, Kenny JD, et al:

Controlled trial of bicarbonate therapy in highrisk premature newborn infants. J Pediatr 1977; 91:771-776.

14. Luttrel C, Finberg L, Drawdy LP: Hemorrhagic encephalopathy induced by hypernatremia: II. Experimental observations on hyperosmolality in cats. Arch Neurol 1959;1:153-160.

15. Finberg L: Dangers to infants caused by changes in osmolal concentration. *Pediatrics* 1977;91:777-778.

16. Finberg L: The relationship of intravenous infusions and intracranial hemorrhage: A commentary. J Pediatr 1977;91:777-778.

17. Papile L, Burstein J, Burstein R, et al: Relationship of intravenous sodium bicarbonate infusions and cerebral intraventricular hemorrhage in prematures. *J Pediatr* 1978;93:834-838.

18. Cavazzuti M, Duffy TE: Regulation of local CBF in normal and hypoxic newborn dog. Ann Neurol 1982;11:247-257.

19. Powell CL, Hernandez MJ, Vannucci RC, et al: The effect of lactacidemia on regional cerebral blood flow in newborn dog. *Ann Neurol* 1981; 10:295.

Aphasia After Left Thalamic Infarction

Philip B. Gorelick, MD; Daniel B. Hier, MD; Louis Benevento, PhD; Susan Levitt, MS; Walter Tan, MD

We examined a 70-year-old woman who became aphasic after a left thalamic infarction. Computed tomographic scan showed injury that was largely limited to the ventral anterior and rostral ventral lateral thalamic nuclei. Speech was characterized by reduced voice volume, impaired auditory and reading comprehension, perseverations, intermittent use of jargon, fluctuations in the ability to perform confrontation naming, extraneous intrusions, verbal paraphasia, intact repetition skills, and fluent speech that was laconic but grammatically correct. We propose that the deficits after left thalamic injury can be grouped into the following four large clusters: extrapyramidal deficits (decreased or fading voice volume), deficits in lexical access (anomia, verbal paraphasia), deficits in vigilance (neologisms, intrusions, fluctuating performance, jargon, perseverations), and comprehension defects.

(Arch Neurol 1984;41:1296-1298)

Aphasia following dominant hemisphere thalamic injury has been reported with infarction,14 hemorrhage,^{1,5-14} tumor,¹⁵⁻¹⁸ stereotaxic surgery,¹⁹⁻²¹ electrostimulation,²²⁻²⁴ arteriovenous malformation.25 and abscess.²⁶ Descriptions of aphasic syndromes are varied. Doubters have argued that the resulting disturbance is an elemental speech disorder rather than true language dysfunction.¹⁸ Pathologic and computed tomographic studies indicate that some lesions may extend beyond the thalamic borders to other subcortical and cortical language structures. We describe an infarction limited largely to the lateral-ventral thalamus associated with features of transcortical aphasia.

REPORT OF A CASE

A 70-year-old, right-handed woman was found wandering aimlessly on a street corner by the police in the early hours of the morning. She was last observed in her podiatrist's waiting room at 4 PM the day before. The police were notified when a relative who was to chauffeur her from the doctor's office reported her missing. Two days before the incident she had "snapped" angrily at her son, an uncharacteristic act for this individual. The night before her speech "did not sound exactly right." However, the following morning, she spoke normally. The police officer who found her described her speech as incoherent.

For the past several years, she had been a widow who lived independently in a retirement home for senior citizens. She rode the bus by herself to visit relatives and performed her own cooking, washing, and cleaning. Although she possessed only a grammar school education, she read daily newspapers and magazines. Recently her vision had been failing due to cataracts. She had insulin-dependent diabetes as well as hypertension treated with hydrochlorothiazide and methyldopa. She did not smoke cigarettes or drink alcohol and had no history of headaches.

On physical examination her BP was 180/100 mm Hg and the radial pulse rate was 80 beats per minute. There were no bruits of the head or neck and facial pulses were symmetrical. The results of the general physical examination were unremarkable.

The initial examination showed a paucity of spontaneous speech. When prodded, she produced fluent empty speech contaminated by neologisms, verbal and literal paraphasias. Voice volume was reduced. She could repeat "boy," "dog," "no *ifs* and's, or *but*'s about it," and "he and she and I are here." She was able to follow commands such as "point to the ceiling,' "close your eyes," and "bend your neck." When instructed to place three differentsized pieces of tissue paper on three separate articles of furniture, she picked up each individual tissue paper and touched it to her nose. She correctly named a watch, a pen, and a spoon but called a cup "another." When a fork was displayed, the patient picked it up, studied it, and then placed it down on her lunch plate. When asked "What is your daughter's name?" she replied, "Every name to your daughter." She referred to her telephone number as "Willis" and stated "Who is in your family?" when asked to name her family members. She could read only two words from a

Accepted for publication Dec 15, 1983. From the Departments of Neurology (Dr Gorelick), Anatomy (Dr Benevento), Otolaryngology, Speech, and Hearing (Ms Levitt), and Diagnostic Radiology (Dr Tan), The University of Illinois College of Medicine, Chicago, and the Department of Neurology (Stroke Service), Michael Reese Hospital and Medical Center, University of Chicago Pritzker School of Medicine (Dr Hier).

Reprint requests to Cerebrovascular Service, Department of Neurology, University of Illinois College of Medicine, Chicago, IL 60612 (Dr Gorelick).

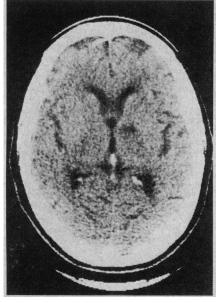

Computed tomographic scan on third hospital day demonstrates nonenhancing lucency of left lateral-ventral thalamus.

simple paragraph at a third-grade level. When shown the word herd on an index card, she responded "rd." She was unable to write a sentence to dictation or to copy a model sentence. When asked to salute or show how a hammer is used, she did not respond. She imitated the examiner saluting when asked to do so. A demonstration by the examiner of hammering (without a hammer in hand) was followed by repetitive saluting with the right hand. Attempts at figure copying produced illegible marks that did not resemble the model. She was unable to describe the inside of a watermelon, the color of a fire engine, or the color of the grass. When asked to group similar pictured faces of unfamiliar individuals, she correctly matched two pairs but attempted no more.

Cranial nerves II through XII, visual fields, and results of funduscopic examinations were normal. An iridectomy scar was noted on the right side and a cataract in the left lens. Pinprick and other noxious stimuli were localized. With eyes closed, the patient correctly named a ball, a fork, and a comb when placed in either hand. Both upper extremities could be raised spontaneously above the head. She reached for objects without any difficulty. There was no weakness of the upper or lower extremities. There was no limb ataxia. Reflexes were present but diminished in the upper and lower extremities. The Babinski sign was not present.

An ECG demonstrated left-sided ventricular hypertrophy. Cardiomegaly was noted on chest roentgenogram. Slowing in the left temporal and right frontal and temporal areas was noted on an EEG. Computed tomography (CT) on the third hospital day demonstrated a nonenhancing lucency in the left lateral-ventral thalamus (Figure). A CT scan repeated on the 12th hospital day was unchanged. On the

Speech Profile (Boston Diagnostic Aphasia Examination)*	
Characteristic	Z Score
Melodic line	+1
Phrase length	+1
Articulatory agility	+1
Grammatical form	+1
Paraphasia in running	
speech	- 1.5
Word finding	-1.5
Auditory comprehension	
(mean)	-1.7
Naming (mean)	-1.0
Repetition (mean)	0.0

*Negative scores indicate greater impairment.

17th hospital day, bilateral carotid and left vertebral angiography was performed. The findings included the following: a shallow plaque with ulceration at the junction of the left internal and common carotid arteries; a nonulcerating, shallow plaque in the distal right common carotid artery and proximal right internal carotid artery; and an area of focal narrowing in the right angular branch of the middle cerebral artery.

During the patient's hospitalization, the Boston Diagnostic Aphasia Examination (BDAE) was administered. Spontaneous speech was fluent, easily articulated with normal intonation, phrase length, and grammatical form. Moderate to severe auditory comprehension deficits were noted. Word-retrieval problems were manifested as a lack of content words. Verbal output was characterized by frequent verbal paraphasias, extended English jargon, and neologisms. Repetition of single words and high-probability sentences was generally intact, although occasional phonemic paraphasias were observed. Repetition of low-probability sentences was poor, with frequent neologistic distortion. Reading and writing skills were severely impaired. the BDAE Z-score profile was consistent with transcortical sensory aphasia (Table).

The patient was discharged to a nursing home on the 18th hospital day without improvement in her language abilities. Aspirin, dipyridamole, insulin, and diuretic therapy were prescribed.

Three months after discharge, a family member reported that the patient's condition had improved substantially. However, she was still "mixed-up" at times. Verbal paraphasias occurred on naming commonplace objects, eg, an oncoming bus would be identified as a train or car. Reading skills were steadily improving. She was again able to read the newspaper.

During the sixth month following hospitalization, the patient was reexamined. She spoke softly, fluently, and spontaneously. Semantic paraphasia was infrequently noted. Writing to dictation was marked by perseveration and poor grammatical construction. She counted backward from 20 to 18 in 15 s when asked to count from 20 to 0 rapidly. One of three pictured presidents was recalled after five minutes. The other two were identified

correctly after visual clues were given. The following were preserved: comprehension of three-step commands; naming (ball, key, spoon, rubber band, wristwatch, buckle and sewing needle); repetition ("he and she and I" and "no if's and's or but's about it"); reading (newspaper); right-left orientation; oral-buccal-lingual and limb praxis; finger identification; eye-hand coordination; simultaneous visual perception; and revisualization ability. There was a subjective increase to pinprick sensation on the left side of the face and trunk and the left arm, leg, and ear; a tremor of the outstretched left upper extremity; slight ptosis of the right eyelid; and a tendency to veer and stumble to the right on gait testing.

A CT scan of the thalamus at 1.5-mm intervals was obtained. Estimated anatomic reconstructions disclosed that the infarction involved the lateral nuclear group, ventral anterior nucleus (VA), ventral lateral nucleus (VL), anterior portion of the posterior limb of the internal cap---sule, and reticular nucleus bordering VA and VL. There was slight extension into the globus pallidus.

COMMENT

This case and others from the literature suggest that injury to the left thalamus is followed by a constellation of deficits that may include reduced or fading voice volume, neologisms, verbal and phonemic paraphasic errors, laconic speech, contaminations, and intrusions. Repetition is nearly always intact. Comprehension is variably affected. Perseveration is often prominent. Several cases, including our own, have shown unexplained fluctuations in or fatigability of speech performance, ie, deterioration of grammatically correct speech into unintelligible jargon. We have divided these deficits into four major clusters: (1) extrapyramidal, (2) lexical access, (3) vigilance, and (4) comprehension.

Decreased or fading voice volume (extrapyramidal cluster) is common with thalamic injury^{1,6,19,20} and appears to reflect an elemental speech disturbance rather than an aphasic disorder.¹⁸ The anatomic basis for this defect may be interruption of extrapyramidal inputs into the thalamus. Fibers from the medial globus pallidus and pars reticularis of the substantia nigra enter the ansa lenticularis to end in VA nucleus and the rostral portion of VL nucleus.^{27,29} In our case the latter two nuclei were involved.

A variety of phenomena that occur after left thalamic injury include decreased spontaneous speech (laconic or sparse speech), anomia, verbal paraphasia, neologisms, and jargon, suggesting marked difficulties in *lexi*- cal access. Anatomic areas that may be important in this process include the supplementary motor region, orbital cortex, and anterior insular cortex.³⁰⁻³² The VA nucleus projects to each of these regions. Furthermore, orbitofrontal cortical projections to insular temporal cortex and the amygdala³² give VA nucleus influence over limbic activity that may affect lexical access. Insular connections with supplementary motor area and cortical association areas³² (including supratemporal plane, frontal, parietal, and occipital regions) may also influence this process.

The large numbers of contaminations, perseverations, semantic paraphasias, intrusions, and neologisms emitted by patients with thalamic injury may reflect more than a defect in lexical access. The failure to suppress incorrect, even outrageous, words suggests a prominent defect in self-regulation of speech (vigilance). This defect could account in part for the neologisms, perseverations, and jargon, as well as for the frequent observations of fluctuations in speech performance.⁷ Others have suspected that the thalamus may play a role in maintaining vigilance. Ojemann^{24,33} has suggested a specific "alerting" function for the VL nucleus. Similarly, Luria²⁵ has suggested that altered vigilance may explain quasiaphasic speech disturbances after thalamic injury. Mohr et al⁷ have speculated that the logorrheic paraphasia and marked speech fluctuations that occur after thalamic injury reflect deregulation of the cortical surface.

Vigilance deficits may reflect interruption of inputs from arousal systems. The VA nucleus receives inputs from the ascending mesencephalic reticular system via the intralaminar and midline thalamic nuclei, which also project diffusely to the cortex and globus pallidus.^{34,35} The VA nucleus is also reciprocally connected with intralaminar nuclei²⁹ and the reticular nucleus.³⁶ These connections help account for the characteristics of the nonspecific thalamic system exhibited by this nucleus.³⁷ In physiologic studies, VA stimulation evokes widespread cortical response.³⁸⁻⁴⁰ The VA is also considered essential for recruiting response.40.41

Comprehension is variably disturbed in thalamic injury. The anatomic basis for this defect may reflect dysfunction of those thalamic projections also necessary for lexical access. In addition, the VA nucleus has a modulating or driving influence on Broca's area. Disruption of this interconnection might produce a comprehension defect by an effect on Wernicke's area via the superior longitudinal fasciculus.³⁰

The exact neuroanatomical basis for the language deficits following left thalamic infarction remains speculative. Physiologic and anatomic evidence suggest that VA nucleus plays a major role. We have proposed that the deficits following dominant lateralventral thalamic injury can be divided into four major clusters. Although it may be argued that these categories are subject to overlap, are too broad in scope, or constitute deficits that are nonspecific, the clusters do help to organize the analysis of deficits following thalamic injury and do provide a framework for clinical-pathologic correlation. These clusters also emphasize the preservation of repetition skills after thalamic injury.

References

1. Demeurisse G, Derouck M, Coekaerts M-J, et al: A study of two cases of aphasia by infarction of the left thalamus, without cortical lesion. *Acta Neurol Belg* 1979;79:450-459.

2. Cohen JA, Gelfer CE, Sweet RD: Thalamic infarction producing aphasia. *Mt Sinai J Med* 1980;47:389-404.

3. McFarling D, Rothi LJ, Heilman KM: Transcortical aphasia from ischemic infarcts of the thalamus: A report of two cases. J Neurol Neurosurg Psychiatry 1982;45:107-112.

4. Graff-Radford NR, Eslinger PJ, Damasio AR, et al: Nonhemorrhagic infarction of the thalamus: Behavioral, anatomical and physiological correlates. *Neurology* 1983;33(suppl 2):164.

5. Fisher CM: The pathologic and clinical aspects of thalamic hemorrhage. *Trans Am Neurol Assoc* 1959;84:56-59.

6. Ciemins VA: Localized thalamic hemorrhage: A cause of aphasia. *Neurology* 1970; 20:776-782.

7. Mohr JP, Watters WC, Duncan GW: Thalamic hemorrhage and aphasia. *Brain Lang* 1975; 2:3-17.

8. Walshe TM, Davis KR, Fisher CM: Thalamic hemorrhage: A computed tomographic-clinical correlation. *Neurology* 1977;27:217-222.

9. Reynolds AF, Harris AB, Ojemann GA, et al: Aphasia and left thalamic hemorrhage. J Neurosurg 1978;48:570-574.

10. Reynolds AF, Turner PT, Harris AB, et al: Left thalamic hemorrhage with dysphasia: A report of five cases. *Brain Lang* 1979;7:62-73.

11. Cappa SF, Vignolo LA: 'Transcortical' features of aphasia following left thalamic hemorrhage. Cortex 1979;15:121-130.

12. Alexander MP, LoVerme SR: Aphasia after left thalamic intracerebral hemorrhage. *Neurol*ogy 1980;30:1193-1202.

13. Kirshner HS, Kistler KH: Aphasia after right thalamic hemorrhage. Arch Neurol 1982; 39:667-669.

14. Chesson AL: Aphasia following a right thalamic hemorrhage. *Brain Lang* 1983;19:306-316.

15. Smyth GE, Stern K: Tumours of the thalamus: A clinico-pathological study. *Brain* 1938; 61:339-374.

16. McKissock W, Paine KWE: Primary tumours of the thalamus. Brain 1958;81:41-63.

17. Cheek WR, Taveras JM: Thalamic tumors. J Neurosurg 1966;24:505-513.

18. Boetz MI, Barbeau A: Role of subcortical

structures, and particularly of the thalamus, in the mechanisms of speech and language. Int J Neuro 1971;8:300-320.

19. Allan CM, Turner JW, Gadea-Ciria M: Investigations into speech disturbances following stereotaxic surgery of parkinsonism. Br J Disord Commun 1966;1:55-59.

20. Bell DS: Speech functions of the thalamus inferred from the effects of thalamotomy. *Brain* 1968;91:619-638.

21. Riklan M, Levita E, Zimmerman J, et al: Thalamic correlates of language and speech. *J Neurol Sci* 1969;8:307-328.

22. Guiot G, Hertzog E, Rondot P, et al: Arrest or acceleration of speech evoked by thalamic stimulation in the course of stereotaxic procedures for parkinsonism. *Brain* 1961;84:363-369.

23. Van Buren JM, Borke RC: Alterations in speech and the pulvinar: A serial study of cerebrothalamic relationships in cases of acquired speech disorders. *Brain* 1969;92:255-284.

24. Ojemann GA: Asymmetric function of the thalamus in man. Ann NY Acad Sci 1977;299:380-396.

25. Luria AR: On quasi-aphasic speech disturbances in lesions of the deep structures of the brain. *Brain Lang* 1977;4:432-439.

26. Panchal VG, Parikh JR, Karapurkar AP, quoted by Chesson AL: Aphasia following a right thalamic hemorrhage. *Brain Lang* 1983;19:306-316.

27. Kuo JS, Carpenter MB: Organization of the pallidothalamic projections in the rhesus monkey. J Comp Neurol 1973;151:201-236.

28. Nauta WJH, Mehler WR: Projections of the lentiform nucleus in the monkey. *Brain Res* 1966;1:3-42.

29. Scheibel ME, Scheibel AB: The organization of the ventral anterior nucleus of the thalamus: A Golgi study. *Brain Res* 1966;1:250-268.

30. Penfield W, Roberts L: Speech and Brain Mechanisms. Princeton, NJ, Princeton University Press, 1959, 138-234.

31. Jonas S: The thalamus and aphasia, including transcortical aphasia: A review. J Commun Disord 1982;15:31-41.

32. Mesulam MM, Mufson EJ: Insula of the old world monkey: III. Efferent cortical output and comments on function. J Comp Neurol 1982; 212:38-52.

33. Ojemann GA: Brain organization for language from the perspective of electrical stimulation mapping. *Behav Brain Sci* 1983;6:189-230.

34. Purpura DP: Operations and processes in the thalamic and synaptically related neural subsystems, in Schmitt FO (ed): *The Neurosciences: Second Study Program.* New York, The Rockefeller Foundation Press, 1970.

35. Jones EG, Leavitt R: Retrograde axonal transport and the demonstration of non-specific projections to the cerebral cortex and striatum from thalamic nuclei in the rat, cat and monkey. *J Comp Neurol* 1974;154:349-378.

36. Jones EG: Some aspects of the organization of the thalamic reticular complex. J Comp Neurol 1975;162:285-308.

37. Jasper HH: Unspecific thalamocortical relations, in Magoun HW (ed): Neurology Section: Handbook of Physiology. Baltimore, Williams & Wilkins Co, 1960, pp 1307-1321.

38. Jasper HH: Functional properties of the thalamic reticular system, in De la Fresnaye JF (ed): Brain Mechanisms and Consciousness. Oxford, England, Blackwell Scientific Publications, 1954.

39. Skinner JE, Lindsley DB: Electrophysiological and behavioral effects of blockage on the nonspecific thalamocortical system. *Brain Res* 1967;6:95-117.

40. Velasco NE, Lindsley DB: Role of orbital cortex in regulation of thalamocortical electrical activity. *Science* 1965;149:1375-1377.

41. Fallon J, Benevento LA: Projections of lateral orbital cortex to sensory relay nuclei in the rhesus monkey. *Brain Res* 1978;144:149-154.